SUSAC'S SYNDROME: A CASE REPORT

Akdag Mehmet¹*, Cevik Ugur², Aguloglu Bulent³, Keklikci Ugur⁴, Hattapoglu Salih⁵, Topcu Ismail⁶

- 1. Assistant Professor, Department of Otolaryngology, Faculty of Medicine, Dicle University, Diyarbakir, Turkey.
- 2. Associate Professor, Department of Neurolgy, Faculty of Medicine, Dicle University, Diyarbakir, Turkey.
- 3. Research assistant, Department of Otolaryngology, Faculty of Medicine, Dicle University, Diyarbakir, Turkey.
- 4. Associate professor, Department of ophthalmology, Faculty of Medicine, Dicle University, Diyarbakir, Turkey.
- 5. Associate Professor, Department of Radiology, Faculty of Medicine, Dicle University, Diyarbakir, Turkey.
- 6. Professor, Department of Otolaryngology, Faculty of Medicine, Dicle University, Diyarbakir, Turkey.

Abstract

Susac's syndrome (SS) is a common infarct arteriolar occlusive disease. It consists of a triad of symptoms: encephalopathy, branch retinal artery occlusions (BRAO), and hearing loss. It usually affects women aged 20 to 40. The precise cause is not known, but the symptoms usually include hearing loss and vision loss.

We report a case of SS in a 52-year-old woman. She initially was admitted to the hospital with signs of loss of consciousness and hearing. An audiogram taken for the patient showed bilateral severe sensorineural hearing loss which affected all frequencies (right 82/80; left 110/78 dB). Speech reception thresholds (SDS) of 65 dB to 70 dB on the left to the right were observed and speech scores could not be obtained. A tympanogram of Curve Type A was obtained. The patient experienced sudden sensorineural hearing loss (SSHL) and treatment of SSHL was started immediately. Patients of long-duration stays at the clinic often experienced decreased vision and reduced coordination. Cranial magnetic resonance imaging (MRI), Axial T2-FLAİR images showed multiple hyperintense lesions involving cerebral white matter, and left internal-external capsule; sagittal T2W images showed hyperintense lesions involving periventriculer cerebral white matter. No significant changes in hearing, but improvements in the patient's coordiantion and vision, were observed at a six-month follow up. The patient was given hearing aids at the follow up as well.

For all those patients with sudden hearing loss, confusion, and blurred vision, retinocohleocerebral disease that Susac's syndrome should be considered. Funduscopic eye examination, audiometry, and MRI are the first steps in diagnosis.

Case report (J Int Dent Med Res 2013; 6: (3), pp. 136-139)

Keywords: Susac's syndome, branch retinal artery occlusions, retinocochleocerebral Vasculopathy.

Received date: 15 July 2013 Accept date: 20 October 2013

Introduction

Susac's syndrome (SS) is a common infarct arteriolar occlusive disease. It consists of a triad of symptoms: encephalopathy, branch retinal artery occlusions (BRAO), and hearing loss. It usually affects women aged 20 to 40, but men are also affected, and the overall age range

*Corresponding author:

Assist.Professor Mehmet Akdag, MD Dicle University Medical School, Department of Otolaryngology, Head&Neck Surgery.
Diyarbakir / TURKEY

E-mail: drmehmetakdag@hotmail.com

can extend from 9 to 72 years. The precise cause is not known, but the symptoms usually include hearing loss and vision loss. Detection of these symptoms that characterize the disease is a cause for investigation. Audiogram bilateral sensorineural hearing loss is especially prominent at low frequencies, and bilateral branch retinal artery occlusion in the distal region in fundoscopy and fluorescein angiography, seen in white and gray matter, in the small, multi-focal increase in density in T2-weighted images of MR scan are also common.

Immunomodulators to antithrombotic drugs have been tested as treatments, but there is no definitive regime. After a period of activity following the course of the self-limiting disease,

patients with signs of blindness, deafness, and dementia have returned to normal life in the late period¹⁻⁴.

Case Report

Here, we report a case of SS in a 52-year-old woman. She initially was admitted to the hospital with signs of loss of consciousness and hearing. She did not describe any additional systemic disease, except thalassemia major, in her history. Otoscopic examination of the patient's eardrum and a standard ear, nose, and throat examination showed all normal. An audiogram taken for the patient showed bilateral severe sensorineural hearing loss which affected all frequencies (right 82/80; left 110/78 dB) (Figure.1).

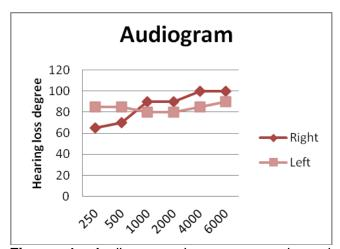

Figure 1. Audiogram shows sensorineural hearing loss.

Speech reception thresholds (SDS) of 65 dB to 70 dB on the left to the right were observed and speech scores could not be obtained. A tympanogram of Curve Type A was obtained. The patient experienced sudden sensorineural hearing loss (SSHL) and treatment of SSHL was started immediately. Patients of long-duration stays at the clinic often experienced decreased vision and reduced coordination.

Acute or subacute encephalopathy often manifests itself as a headache, impaired cognition and memory, ataxia, dysarthria, vertigo, or corticospinal tract dysfunction. Psychiatric features include personality changes and strange behavior, which also appeared. Ophthalmic and neurological consultations were requested. Cranial magnetic resonance imaging (MRI), Axial

T2-FLAİR images showed multiple hyperintense lesions involving cerebral white matter, and left internal-external capsule (Figure 2); sagittal T2W images showed hyperintense lesions involving periventriculer cerebral white matter (Figure 3).

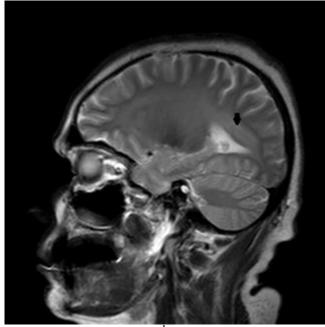

Figure 2. Axial T2-FLAİR images shows multipl hyperintense lesions involving cerebral white matter(black arrows), and left internal-external capsule(arrows).

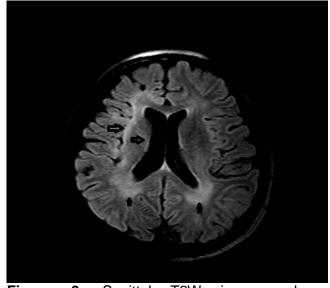

Figure 3. Sagittal T2W images shows hyperintense lesions involving periventriculer cerebral white matter (arrow).

Slow wave activity was observed in the EEG (Alpha rhythm). Prominent vascular

abnormalities were not found in the CT angiography. Both blood levels of antithrombin (56. 2 %) and hemoglobin (7.82 Ü) were low. The Von Willebrant factor was high (298.2%). The antinuclear antibody (ANA) and other immunulogic tests were negative.

There was observed discontinuity in the left temporal retinal arteriolar vascular when a funduscopic eye examination was performed. The council of neurology and ophthalmology established, as a result of correct diagnosis based on the above triad of clinical symptoms in conjunction with the MRI and fundoscopic findings(Figure.4), that Susac's syndrome was present and followed this diagnosis with medical treatment. When SS is diagnosed, the standard therapy includes intravenous steroid.

No significant changes in hearing, but improvements in the patient's coordination and vision, were observed at a six-month follow up. The patient was given hearing aids at the follow up as well.

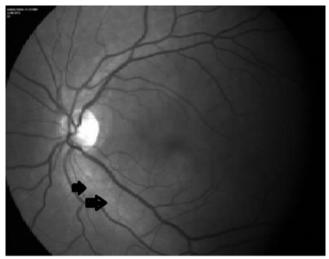

Figure 4. Funduscopy shows discontinuity in the left temporal vascular retinal arteriolar.

Discussion

As with all diseases, diagnosis is achieved via an examination of medical history, physical examinations, and diagnostic laboratory and radiological studies combined together, as with a puzzle. Because SS is considered a rare disorder, the diagnosis may be more difficult. SS is a rare but important differential diagnosis in numerous neurological, psychiatric, ophthalmological, and ear, nose and throat disorders³.

In SS, occlusions of microvessels, presumed to be mediated by an autoimmune response to an as-yet unknown antigen, lead to a characteristic clinical triad of central nervous system dysfunction. branch retinal occlusions. and sensorineural hearing impairment. Improved understanding of this disorder is crucial, therefore, to ensure that patients receive appropriate treatment and care. Most existing studies on SS are based on reports of single patients and small case studies. Dörr et al.3 completed a review, the goal of which was to extend these previous, primarily anecdotal findings by collecting data from all 304 cases of Susa'sc syndrome that have been published worldwide. Although a detailed pathomechanism remains to be elucidated, SS is associated with a microangiopathy of the brain, retina, and cochlea^{2,3,4}.

The associated hearing loss is caused by cochlear impairment and has been attributed to infarction of the cochlear apex in the vascular regio of small end arteries^{7,8}. Audiometry reveals sensorineural hearing loss that is usually in the low- to mid-frequency range. Audiometry reports (when documented) revealed sensorineural hearing loss, more commonly bilateral than unilateral, in almost every patient³. Although hearing loss is included in the triad of SS, in fact, there are no details reporting types or analyses of hearing in the existing reviews of SS³ or other case reports. A flat-type audiogram is available in the case of the 52-year-old woman whose hearing loss affected all frequencies. Although the hearing test was repeated four times in one year, no changes in audiometry were identified. The patient's hearing loss was found to be irreversible. These results may be associated with the patient's advanced age and with the thalassemia major present as a co-morbid.

Audiometry procedures should be performed in every case as early as possible during the course of the disease, as even normal findings can provide important information for the evaluation of subtle changes in these measures during follow up.

The associated retinopathy is characterized by multiple peripheral retinal arteriolar branch occlusions that can be seen during ophthalmoscopic examination or retinal fluorescein angiography. In this case, retinal fluorescein angiography wasn't performed after recognition of the brain MRI findings because

informed consent from the patient could not be obtained. But discontinuity was observed in the left temporal retinal arteriolar vascular during a funduscopic eye examination (Figure 3). Visual acuity may normal or reduced, and retinal fluorescein angiography may observed as normal, even when branch retinal artery occlusion and arterial wall hyperfluorescen_exist.

There were multiple hyperintense lesions involving cerebral white matter, and left internalexternal capsule and hyperintense lesions involving periventriculer cerebral white matter in the MRI images. Observed signal changes with the thinning along corpus callosum were also present. The most striking MRI finding in patients with SS is that the characteristic callosal lesions. centrum semiovale. internal capsule, periventricular white matter, brainstem, cerebellum, cerebral and cerebellar peduncles, basal ganglia, and thalamus may all be involved^{6,7,7,9,10}

Based on the findings described above (the presence of SSHL, reduction of visual acuity, encephalopathy realted to psychotic disorders), SS was diagnosed by multidisciplinary team.

Both the cause and the pathogenesis of this microangiopathy remain unclear. High Von Willebrant levels and low level of antithrombin do not support the clotting factors of pathogenesis. Elevation of a blood-clotting protein, factor VIII, has been suggested as a finding of potential pathophysiological relevance in syndrome¹⁰. The present patient had a negative value for antinuclear antibody (ANA), while a mild elevation of ANA titre was evident in 22 of the 304 patients included in the Dörr et al. study³. However, the simple detection of elevated ANA alone is not sufficient for the diagnosis of Susac's syndrome¹².

suspected patients with Susac's syndrome, diagnostic procedures in addition to those described above are often performed, comprehensive screening autoantibodies and clotting abnormalities, CSF analysis, EEG, cerebral catheter angiography (CAA), and leptomeningeal biopsy. Whether such 12. Susac, JO, Egan RA, Rennebohm, RM, Lubow M. Susac's tests can provide clinically relevant information remains unclear. Despite a considerable number 13. Tan E M, et al. Range of antinuclear antibodies in "healthy" of patients being subjected to invasive diagnostic procedures, such as brain biopsy or cerebral angiography, in many cases these procedures did not aid the diagnosis3.

Therefore, the appearance of the full triad of symptoms is important for diagnosis.

Conclusions

For all those patients with sudden hearing loss, confusion. and blurred vision, retinokohleoserebral Susac's syndrome should be considered. Funduscopic eye examination, audiometry, and MRI are the first steps in diagnosis.

Declaration of Interest

The authors report no conflict of interest and the article is not funded or supported by any research grant.

References

- 1. Petty GW, Engel AG, Younge BR, Duffy J, Yanagihara JD, Parisi T, Lucchinetti CF, Bartleson JE, Kasperbauer JL, Rodriguez M. Retinocochleocerebral vasculopathy. Medicine (Baltimore) Jan 1998, 77(1): 12-40.
- Susac JO, Hardman JM, Selhorst JB: Microangiopathy of the brain and retina. Neurology 1979, 29(3): 313-316.
- 3. Dörr J, Krautwald S, Wildemann B, Jarius S, Ringelstein M, Duning T, Aktas O, Ringelstein EB, Paul F, Kleffner I. Characteristics of Susac's syndrome: a review of all reported Advance online publication, 30 April doi:10.1038/nrneurol.2013.82.
- Petty GW, Engel AG, Younge BR, Duffy J, Yanagihara T, Lucchinetti CF, Bartleson JD, Parisi JE, Kasperbauer JL, Rodriguez M: Retinocochleocerebral vasculopathy.
- 5. O'Halloran HS, Pearson PA, Lee WB, Susac JO, Berger JR: Microangiopathy of the brain, retina, and cochlea (Susac's syndrome). A report of five cases and a review of the literature. Ophthalmology 1998, 105(6): 1038-1044
- 6. Petty GW, Engel AG, Younge BR, et al. Retinocochleocerebral vasculopathy. Medicine (Baltimore) 1998, 77: 12-40.
- 7. Monteiro ML, Swanson RA, Coppeto JR, Cuneo RA, DeArmond SJ, Prusiner SB. A microangiopathic syndrome encephalopathy, hearing loss, and retinal arteriolar occlusions. Neurology 1985, 35: 1113-1121,
- 8. Petty GW, Yanagihara T, Bartleson JD, Younge BR, Mokri B. Retinocochleocerebral vasculopathy [abstract P30]. Ann. Neurol. 30 1991, 245,
- 9. O'Halloran HS, Pearson PA, Lee WB, Susac JO, Berger JR. Microangiopathy of the brain, retina, and cochlea (Susac's syndrome): a report of five cases and a review of the literature. Ophthalmology 1998, 105: 1038-1044.
- 10. Susac JO. Susac's syndrome: the triad of microangiopathy of the brain and retina with hearing loss in young women. Neurology 1994, 44: 591-593.
- 11. Saenz R, Quan AW, Magalhaes A, Kish K. MRI of Susac's syndrome. AJR Am J Roentgenol 2005, 184: 1688-1690.
- 1975-2005 microangiopathy/autoimmune syndrome: endotheliopathy. J. Neurol. Sci. 2007, 257: 270-272.
- individuals. Arthritis Rheum 1997, 40: 1601-1611.